

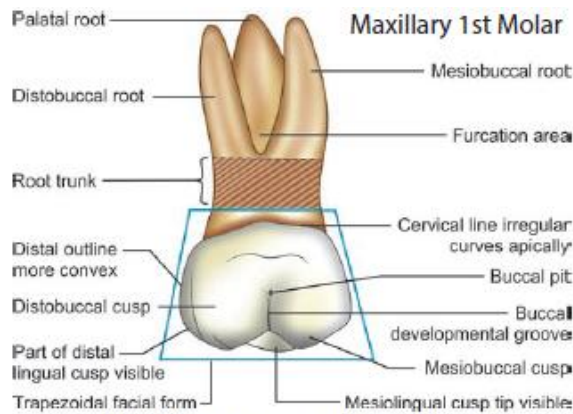


Figure 12.7 Maxillary 1st molar—buccal aspect

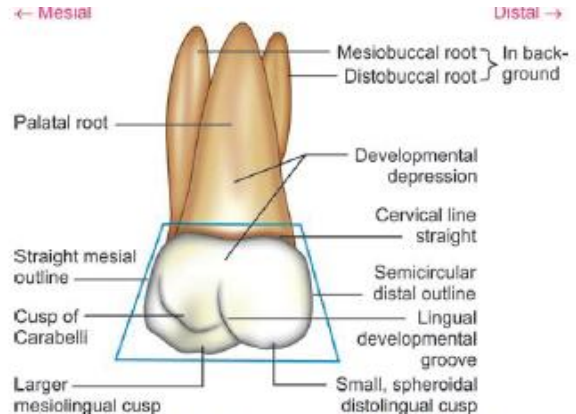

Figure 12.8 Maxillary 1st molar—lingual aspect



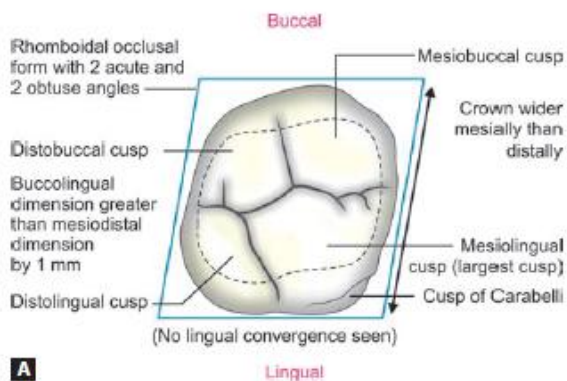

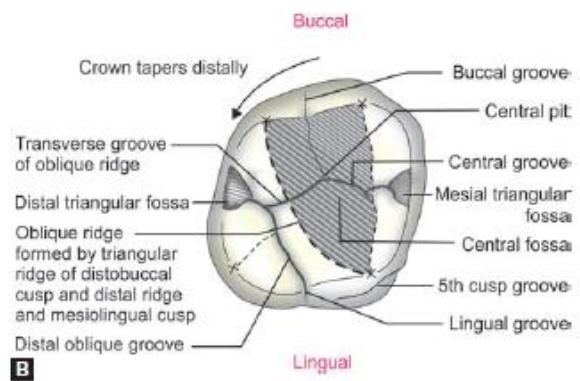

Figures 12.11A and B Maxillary 1st molar—occlusal aspect

← Lingual

Buccal →

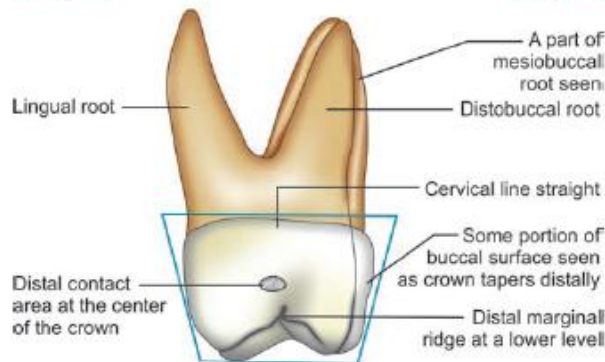

Figure 12.10 Maxillary 1st molar—distal aspect

← Buccal

Lingual →

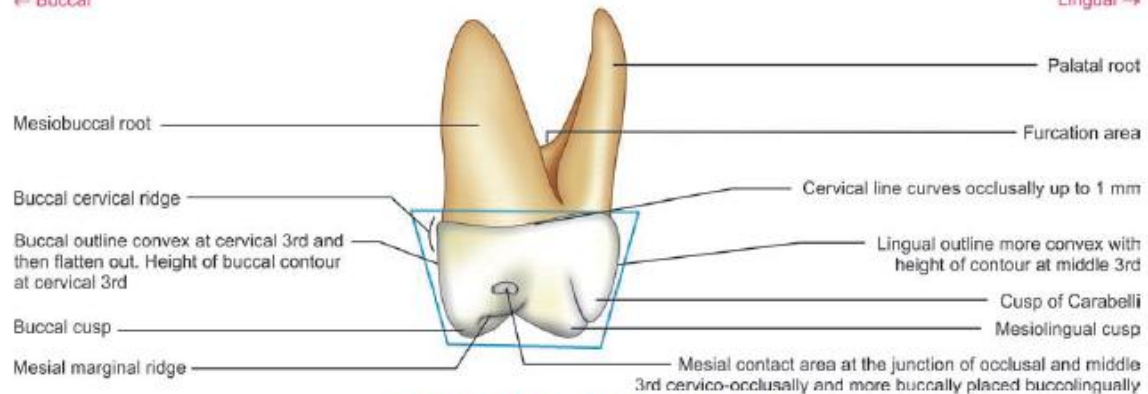

Figure 12.9 Maxillary 1st molar—mesial aspect

Flow chart 12.2 Maxillary 1st molar—summary



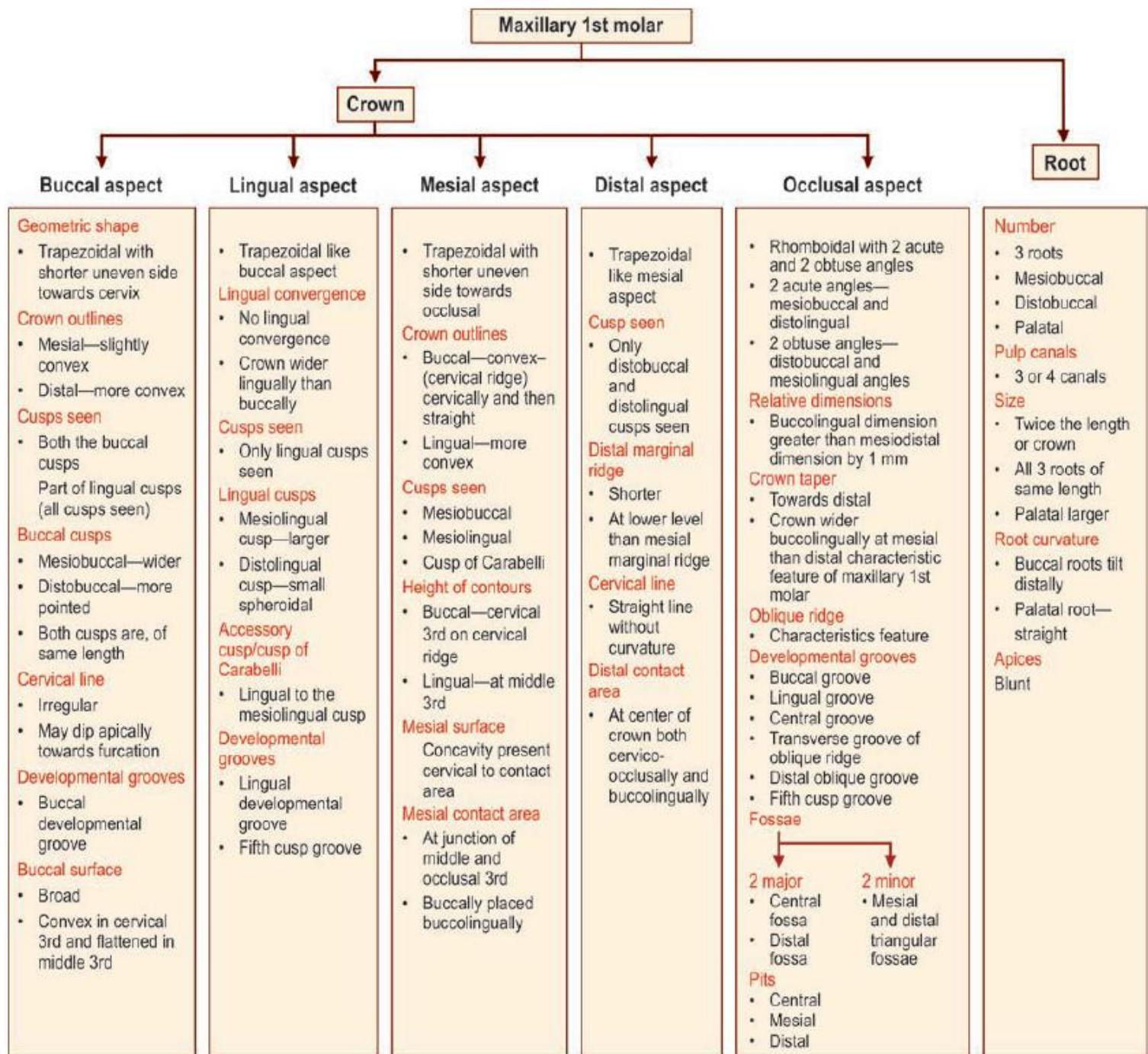

Flow chart 12.1 Maxillary 1st molar—major anatomic landmarks



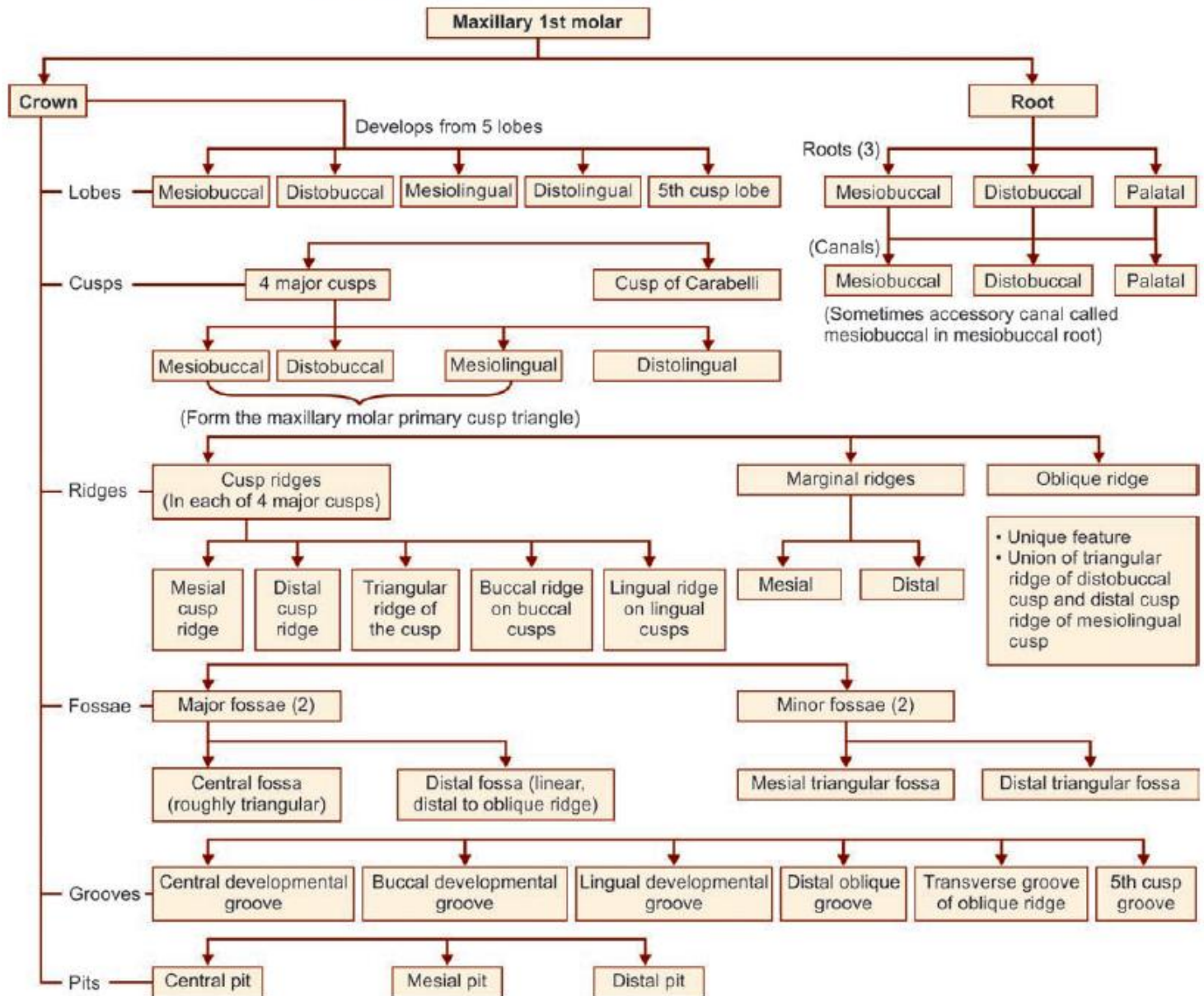

Box 12.1 Maxillary 1st molar—identification features

Identification features of maxillary 1st molar

- The tooth has a large crown and three roots
- The crown is wider buccolingually than mesiodistally
- Its occlusal aspect is rhomboidal
- The cusp of Carabelli is a unique feature of maxillary molar, present lingual to the mesiolingual cusp
- Another characteristic feature of maxillary molar is the oblique ridge running obliquely from the mesiolingual cusp to the distolingual cusp.

Side identification

- When viewed occlusally, the crown is wider mesially than distally
- By locating the cusp of Carabelli that is located lingual to the mesiolingual cusp
- The buccal roots tend to have a distal inclination.

Maxillary 2nd Molar

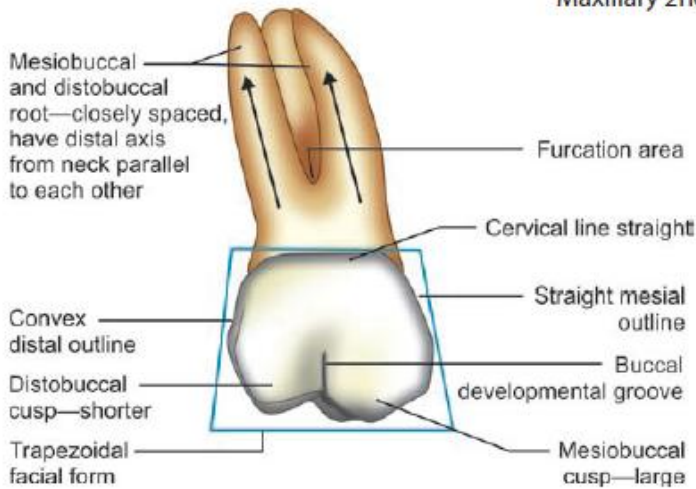

Figure 12.20 Maxillary 2nd molar—buccal aspect

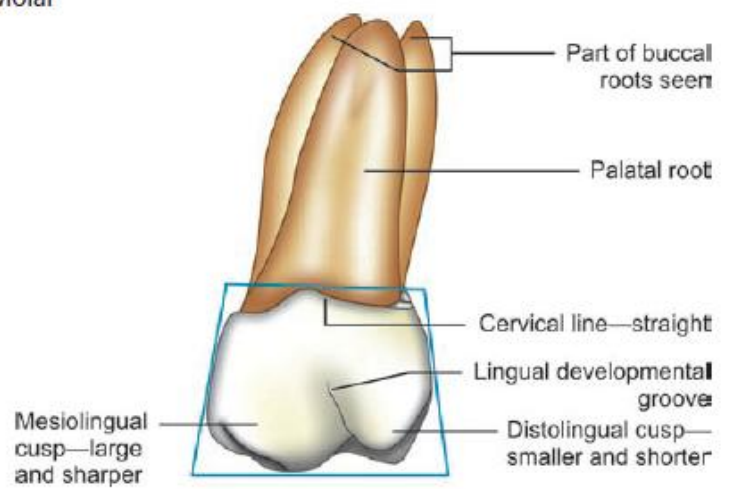

Figure 12.21 Maxillary 2nd molar—lingual aspect

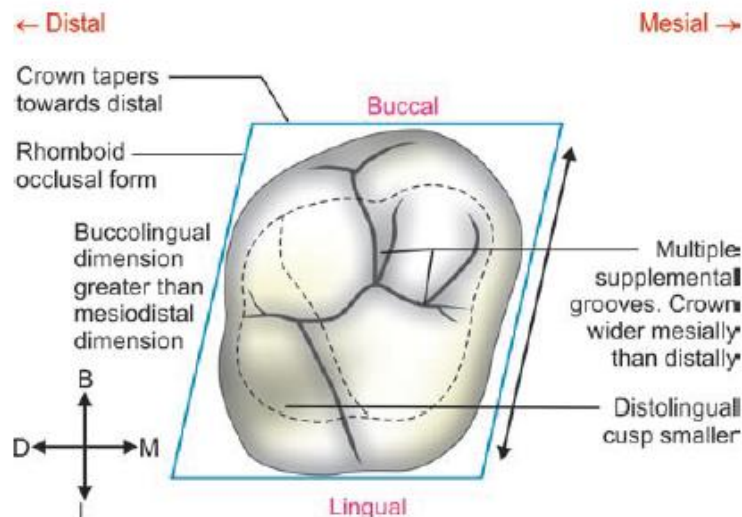

Figure 12.24 Maxillary 2nd molar—occlusal aspect

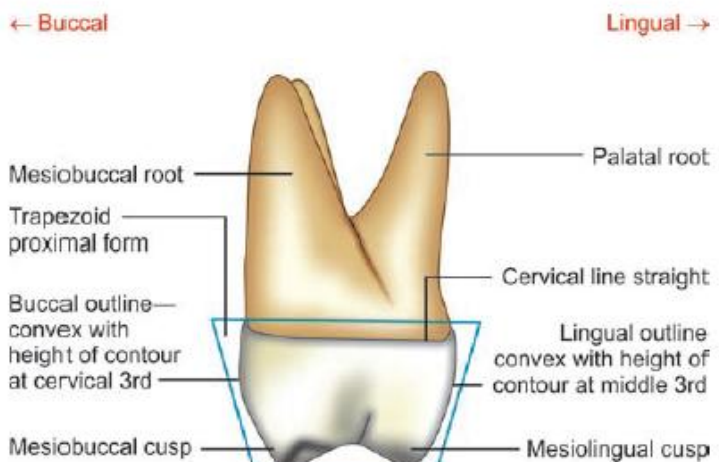

Figure 12.22 Maxillary 2nd molar—mesial aspect

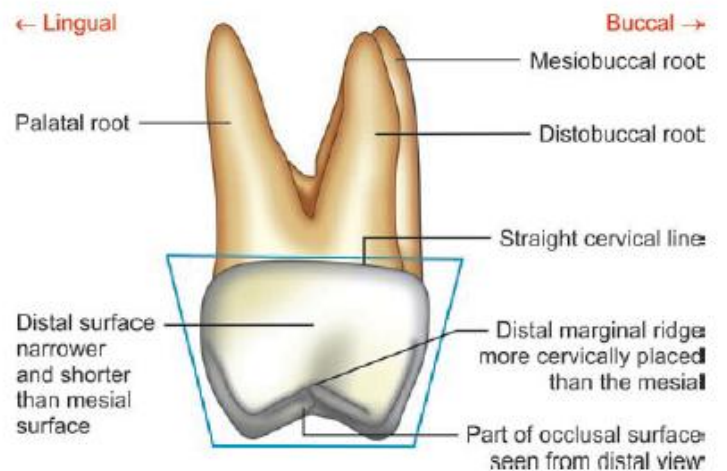

Figure 12.23 Maxillary 2nd molar—distal aspect

Flow chart 12.4 Maxillary 2nd molar—summary



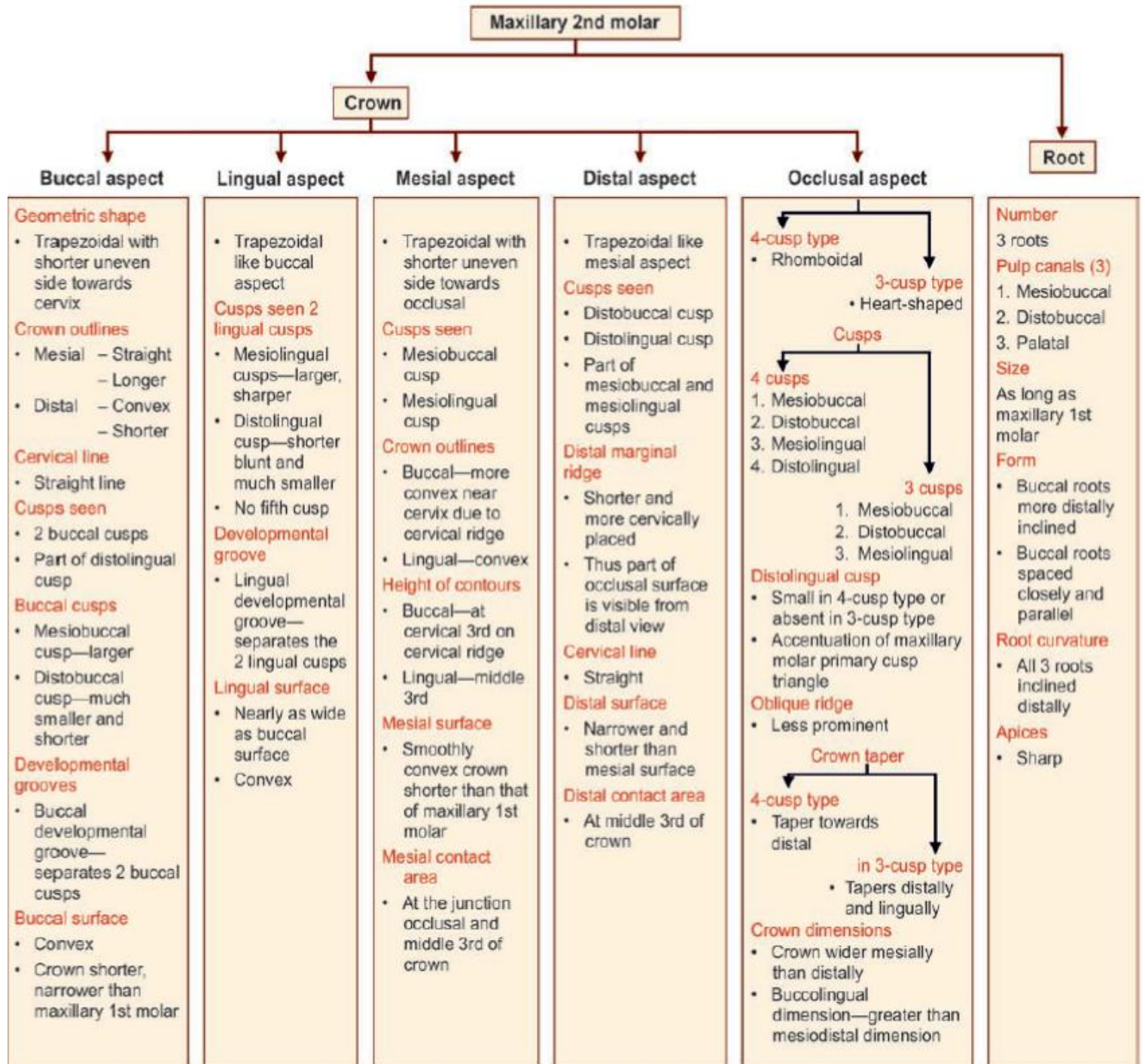

Flow chart 12.3 Maxillary 2nd molar—major anatomic landmarks



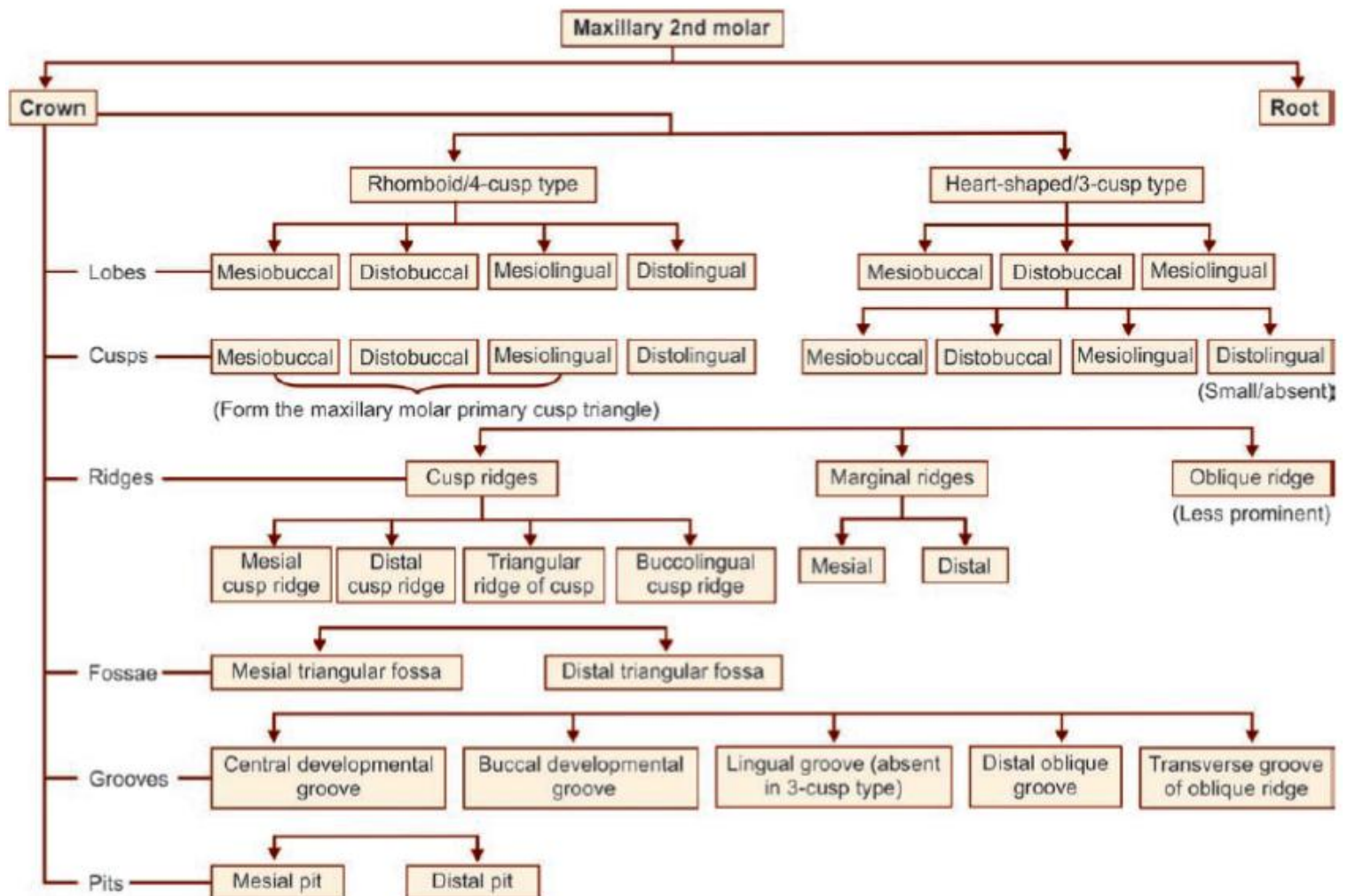

Box 12.2 Maxillary 2nd molar—identification features

Identification features of maxillary 2nd molar

- Crown is shorter with comparatively long roots. The root is trifurcated
- There is no evidence of the 5th cusp development
- Mesiolingual cusp is the largest
- Distolingual cusp is small or absent
- The oblique ridge is less prominent
- The roots do not spread out much, tend to fuse and have a distal inclination.

Side identification

- The crown is wider mesially than distally
- The distolingual cusp is small or absent
- The roots are not wide apart and are inclined distally.

Maxillary 3rd Molar

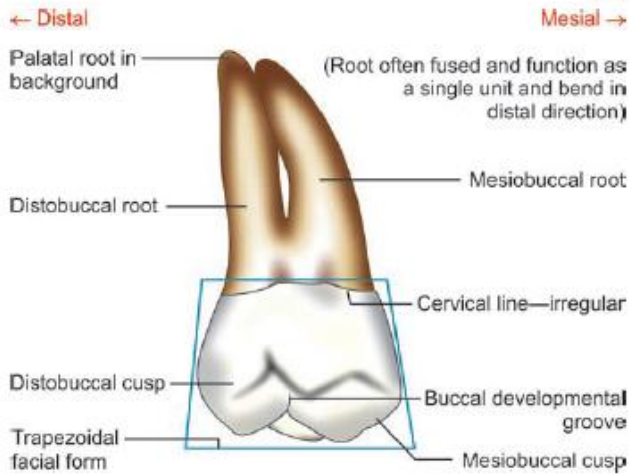

Figure 12.30 Maxillary 3rd molar—buccal aspect

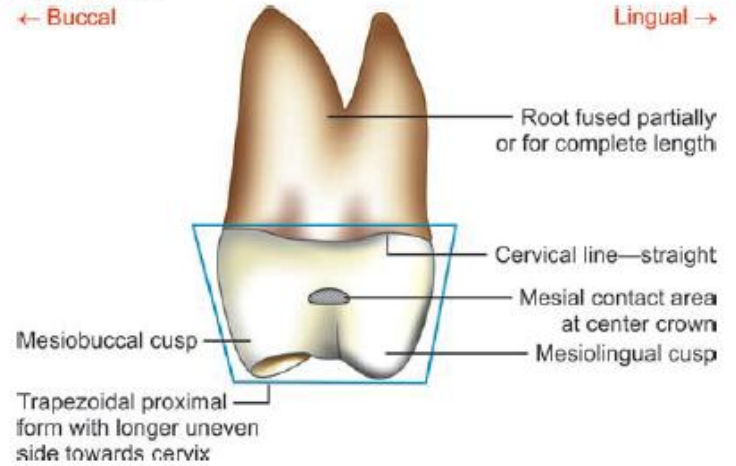

Figure 12.31 Maxillary 3rd molar—lingual aspect

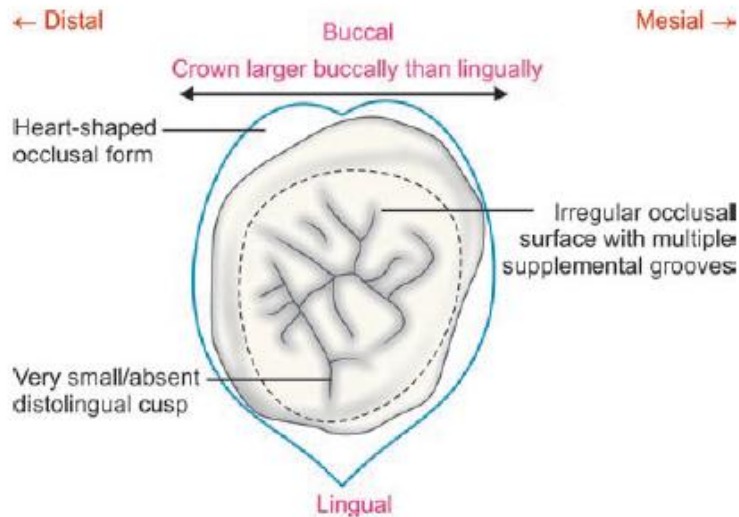

Figure 12.34 Maxillary 3rd molar—occlusal aspect

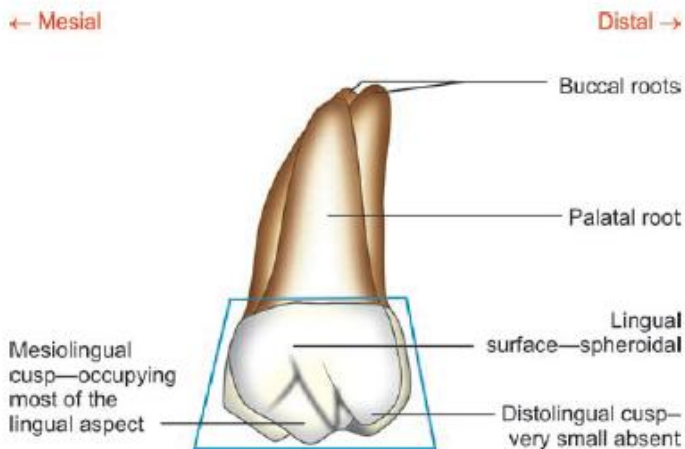

Figure 12.32 Maxillary 3rd molar—mesial aspect

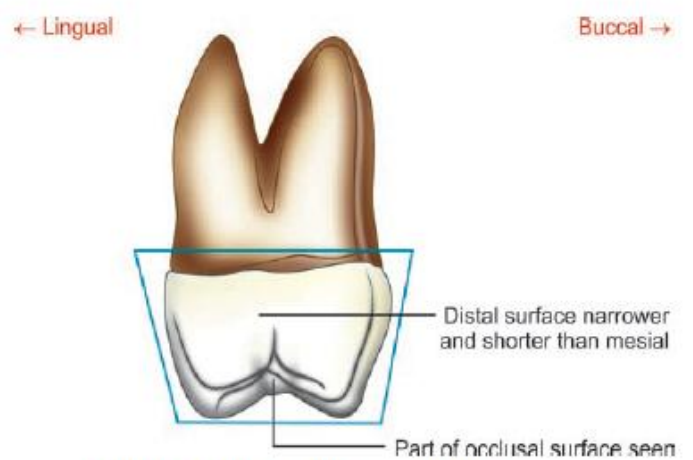

Figure 12.33 Maxillary 3rd molar—distal aspect





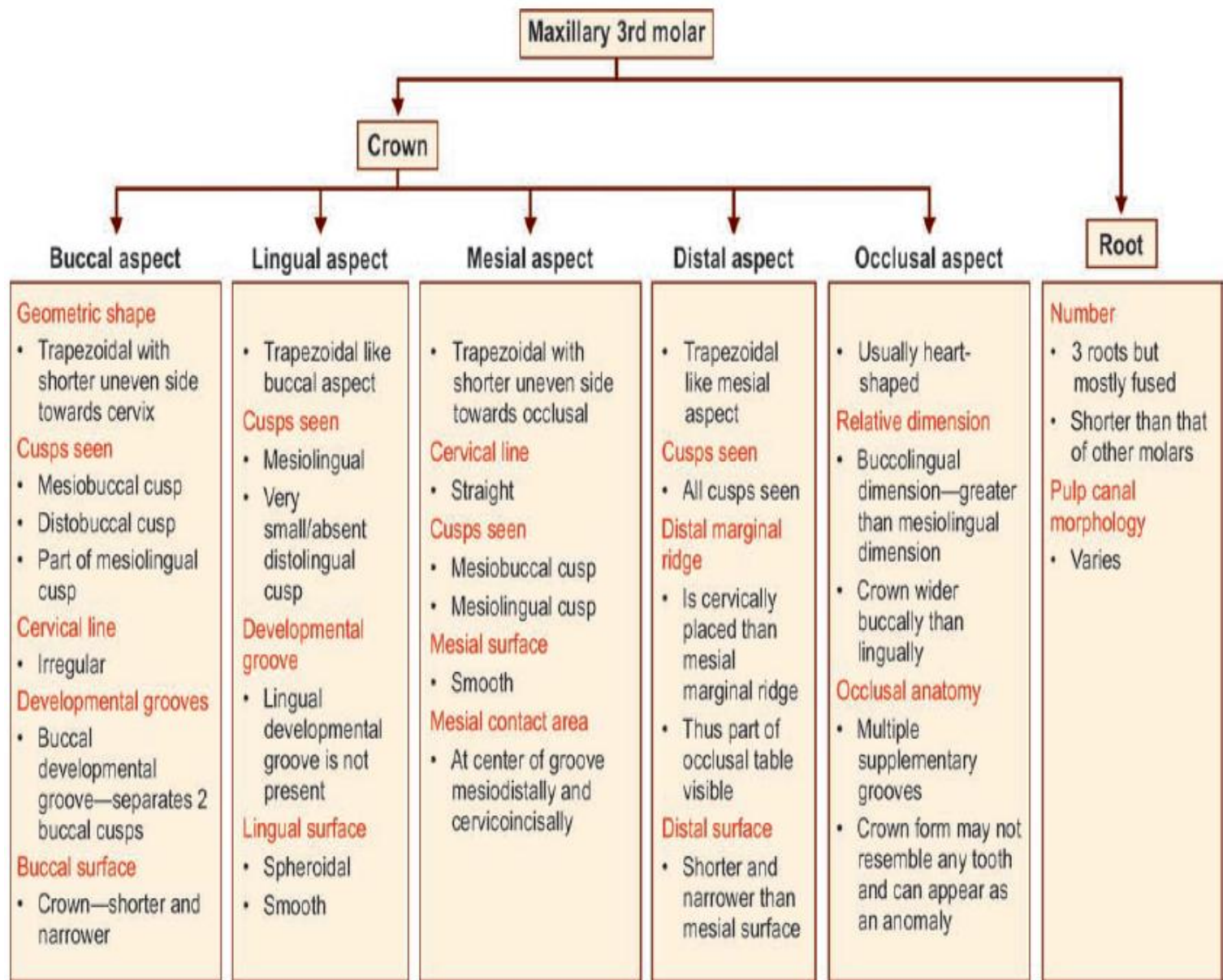

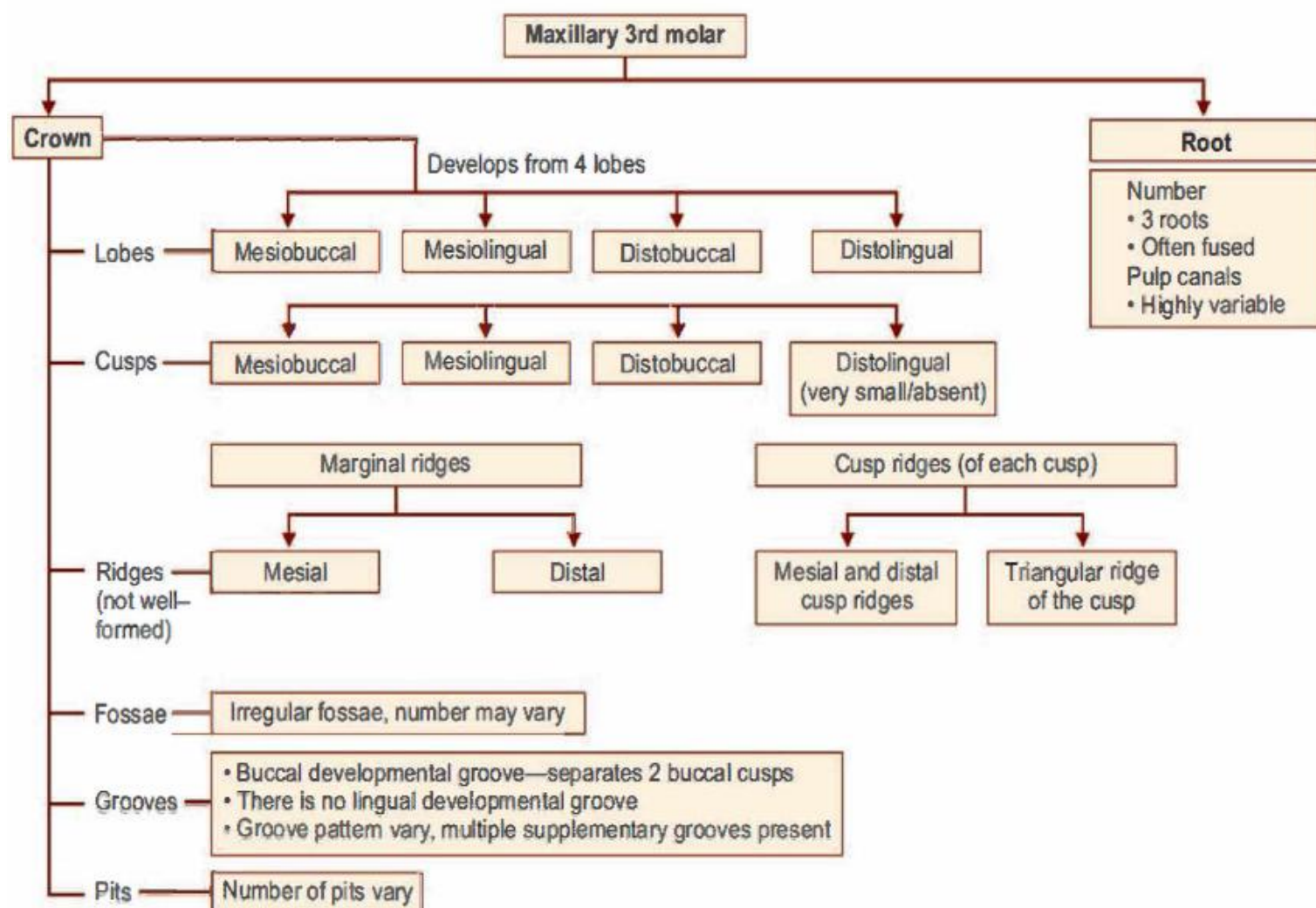

Box 12.3 Maxillary 3rd molar—identification features

Identification features of maxillary 3rd molar

- Smaller tooth with fused roots
- The crown has heart shaped occlusal outline with a well-developed mesiolingual cusp forming most of the lingual portion
- Very small or no distolingual cusp
- Multiple supplemental grooves and several small tubercles giving an irregular occlusal form to the tooth.